CAP TODAY

PATHOLOGY + LABORATORY MEDICINE + LABORATORY MANAGEMENT

Discordant IHC/PCR test results for mismatch repair status in colorectal adenocarcinoma

CAP TODAY and the Association for Molecular Pathology have teamed up to bring molecular case reports to CAP TODAY



readers. AMP members write the reports using clinical cases from their own practices that show molecular testing's important role in diagnosis, prognosis, and treatment. The following report comes from Duke University Medical Center. If you would like to submit a case report, please send an email to the AMP at amp@ amp.org. For more information about the AMP and all previously published case reports, visit www.amp.org.

Jenna McCracken, MD, PhD Jadee Neff, MD, PhD

Mismatch repair (MMR) status testing is recommended for all patients with colorectal carcinoma to identify those at risk for Lynch syndrome, inform disease prognosis, and guide therapeutic management.^{1,2} Germline mutations in MMR genes and consequent microsatellite instability (MSI) are hallmarks of Lynch syndrome, an autosomal dominant disorder associated with a high risk of developing colorectal, endometrial, ovarian, and hepatobiliary tract cancers. Patients and family members with Lynch syndrome benefit from increased cancer surveillance and more radical surgery.¹ Ten to 15 percent of sporadic colorectal cancers are also MMR deficient due to MLH1 hypermethylation and are notable for BRAF mutations.^{3,4} Regardless of germline status, all patients with defective MMR have a better overall prognosis with fewer liver and lymph node metastases.^{1,5} Tumors with defective MMR are less responsive to 5-fluorouracil-based chemotherapy and more sensitive to the immunomodulatory drug pembrolizumab.^{6,7} For these reasons, it is now generally accepted that all patients with newly diagnosed colorectal cancer should be screened for MMR status, a strategy endorsed by the National Comprehensive Cancer Network.8

Microsatellites are tandemly repeated DNA sequences distributed throughout the genome that, due to their redundant nature, are particularly prone to slippage and duplication/deletion errors during DNA replication. The stability of microsatellites is dependent upon functional MMR proteins. The two most common MMR testing modalities are complementary in nature: an immunohistochemical assay for the presence/absence of MMR proteins and a PCR-based assay for microsatellite length polymorphisms. A normal IHC result is defined by the intact nuclear expression of MMR proteins, of which four are commonly tested: MLH1, MSH2, MSH6, and PMS2.9 A typical PCR panel examines five microsatellite markers, and samples with alterations in 40 percent (two or more) of these markers are resulted

as MSI-high (MSI-H), whereas those with alterations in less than 40 percent (a single marker) are resulted as MSIlow (MSI-L), and those without any alteration are resulted as microsatellite stable (MSS).¹⁰ As changes in microsatellite length are a molecular manifestation of MMR protein dysfunction, the two tests are highly concordant.¹¹ Per the NCCN, either IHC or PCR is an acceptable screening method for MMR status,⁸ although many institutions elect to perform both tests. Here, we report a case of a patient with colon cancer whose IHC and PCR tests returned discordant results, discuss the pros and cons of different testing methods, and explain what the discordant results might mean with respect to possible etiologies and clinical interpretation.

Case. The patient, a 62-year-old Caucasian male, presented to the emergency room with a five-month history of shortness of breath and intermittent dark tarry stools. Initial workup revealed anemia (Hgb 5.4 g/ dL) and a positive fecal occult blood test. The patient's family history was notable for colon cancer in his mother and two other maternal relatives, a maternal cousin with polyposis and a maternal grandmother who died of metastatic cancer of unknown primary. He had two abnormal colonoscopies nine and 10 years prior, for which he was offered surgical therapy but declined (prior histopathology unknown to authors).

A diagnostic colonoscopy revealed

a 9-cm ulcerated splenic flexure mass with invasive adenocarcinoma. Complete resection of the mass one month later identified a mucinous colonic adenocarcinoma with invasion into the subserosal adipose tissue and two lymph nodes positive for metastasis (pT3 N1b). Tissue from the resection specimen was submitted for MMRdeficiency testing by IHC and MSI testing by PCR, which returned discordant results. The IHC test showed retained expression of MLH1, MSH2, MSH6, and PMS2 in the neoplastic cells (Fig. 1). However, the PCR analysis identified MSI in five of five mononucleotide repeat alleles, an MSI-high result (Fig. 2). Despite the normal IHC result, the abnormal PCR result was deemed sufficient evidence of defective mismatch repair. The suspicion for a germline mutation was high because sporadic colorectal cancers with defective MMR typically show high MSI with concurrent loss of MLH1 and PMS2 by IHC.³ Thus the patient's IHC and PCR results in combination with his strong family history of malignancy prompted referral for genetic counseling for further risk management for the patient and his family members.

The genetic counselor, in accordance with the testing strategies outlined by the NCCN⁸ recommended germline testing as well as next-generation sequencing of the tumor to aid in identifying mutation-specific therapies and potential clinical trials. Germline testing identified a heterozygous pathogenic mutation in the MSH6 gene, c.1634_1635delAA, which causes a frameshift mutation with loss of function and premature protein truncation. This finding was diagnostic of Lynch syndrome. The NGS panel identified 13 somatic alterations in the tumor, including mutations in KRAS, APC, and TP53. No reportable alterations were identified in MLH1, MSH2, PMS2, EPCAM, or BRAF.

Discussion. The decision to screen with either IHC, PCR, or both assays requires careful consideration of the

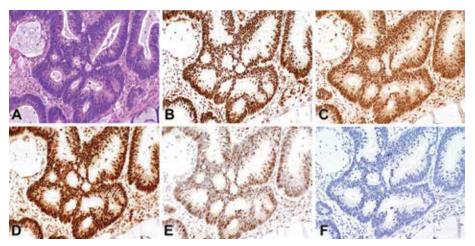

Fig. 1. Mismatch repair testing by immunohistochemistry demonstrates intact expression of DNA mismatch repair proteins in the neoplastic cells. A H&E; B MLH1; C PMS2; D MSH2; E MSH6; and F IHC negative control. Photomicrographs were taken with a $40 \times$ magnification objective.

technical aspects and limitations of each method.^{9,10} IHC is an attractive screening assay because it is relatively inexpensive and simple to perform in most pathology laboratories. IHC can be performed on small biopsies composed entirely of tumor tissue. The IHC staining pattern may also suggest which gene (MLH1, MSH2, MSH6, or PMS2) is affected, allowing for efficient triaging of further analysis. A problematic aspect of IHC testing is that staining may vary in intensity or lack convincing positive internal controls, and interpretation requires an experienced pathologist. The greatest limitation of IHC is that not all pathogenic MMR mutations result in loss of immunoreactivity, such as missense mutations or frameshift/truncation mutations that interfere with protein function without altering the antigenic portion of the protein. A study by Bartley, et al., determined that 11.8 percent of MSI-H carcinomas retained IHC expression of all four MMR proteins, yielding a false normal IHC result.¹¹ Thus, a screening strategy using solely IHC will miss a significant proportion of MSI-H tumors.

PCR-based MSI assays can identify tumors with defective MMR regardless of MMR protein status. While the majority of germline MMR mutations occur within the proteins MLH1, MSH2, MSH6, and PMS2, the MMR machinery relies on myriad other genes and gene products such as MSH3, PMS1, or EPCAM, which can also cause MMR deficiency when mutated.¹⁰ Such mutations would be successfully identified by PCR, but not IHC. PCR assays are comparatively simple to evaluate and less susceptible to interpretation errors. Indeed, studies have shown that the reproducibility of PCR-based MSI testing is close to 100 percent.¹⁰ However, the assay must be performed in a more specialized laboratory, and the turnaround time is typically longer than that of IHC. PCR also requires both normal and tumor tissue for comparison, which may not be present in all small tissue biopsies, thus necessitating surgical resection for complete assessment. Unlike IHC, PCR results provide no clues as to which gene may contain the underlying mutation, thus offering no cost savings in triaging further analysis. Another important caveat is mutation of MSH6, which, due to functional redundancy in the MMR system, may or may not cause MSI that is detectable by PCR. A screening strategy that uses only PCR would identify such a tumor as MSS, a false normal result. Thus, neither IHC nor PCR is equipped to identify 100 percent of tumors with defective MMR, a problem that may be solved by next-generation sequencing, which can simultaneously detect MSI and screen for mutations in MMR genes. Currently, NGS is cost prohibitive as a screening strategy, but as costs continue to fall, NGS may supersede IHC and PCR as the favored test, as a recent study showed NGS assays to have sensitivity and specificity approaching 100 percent.^{12,13}

Screening strategies differ by institution and may vary within the institution depending on the level of clinical suspicion for Lynch syndrome. Numerous studies have concluded that IHC and PCR have comparable sensitivity and specificity in detecting defective MMR.^{4,9,10} Although the NCCN recommends using only one test initially, the panel also acknowledges that when clinical suspicion for Lynch syndrome is high, a normal result via one method may warrant testing via a second

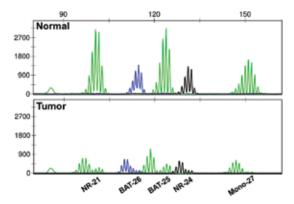

Fig. 2. PCR-based analysis of microsatellite length demonstrates microsatellite instability. Five mononucleotide repeat loci are assessed, comparing normal tissue (top panel) to tumor tissue (bottom panel).

method.⁸ At our institution, we favor concurrent initiation of IHC and PCR to minimize the patient impact of rare false normal results, despite the increased cost of redundant testing. However, this strategy can (albeit rarely) yield discordant results, as in this case. The aforementioned study by Bartley, et al., sought to quantitate the frequency of clinically significant discordances at the authors' own institution over an eight-year period and identified IHC/PCR disagreement in 13 of 591 (2.2 percent) colorectal tumors.¹¹ The majority of discordant tumors showed normal IHC with MSI-H PCR. A subset of these cases was ultimately determined to have germline alterations in MSH2, MLH1, or PMS2, reinforcing the concept of nonfunctional MMR proteins with retained antigenicity. The remaining cases remained unresolved, but possible explanations include defects in one of the lesser-known accessory MMR proteins. The converse discordance is also possible: abnormal IHC with MSS PCR. Possible explanations for this scenario include contamination of the PCR reaction with excess normal cells, loss of MSH6 IHC staining in the setting of prior chemotherapy or radiotherapy, or retained mismatch repair function in patients with germline MSH6 mutations.¹⁴ When discordant IHC and PCR test

> results occur, the tumor should be considered defective in MMR, and patients should be referred to genetic counseling for consideration of germline testing.

> **Summary.** Given the implications for disease prognosis, surveillance, and predicted responses to therapy, it is recommended that all patients with newly diagnosed colorectal carcinoma undergo testing for MMR status. MSI testing by PCR and MMR protein assessment by IHC are highly concordant,

but neither test alone is sufficient to capture 100 percent of tumors with defective MMR, and therefore dual PCR and IHC testing is an acceptable practice. Discordant IHC and PCR results, recently estimated to occur in 2.2 percent of colorectal tumors, most commonly reflect mutated nonfunctional MMR proteins with retained antigenicity.¹¹ Discordant results should be interpreted as defective MMR, and additional testing should be performed to rule out a germline mutation. 1. Ryan E, Sheahan K, Creavin B, Mohan HM, Winter DC. The current value of determining the mismatch repair status of colorectal cancer: a rationale for routine testing. *Crit Rev Oncol Hematol.* 2017;116:38–57.

2. Sepulveda AR, Hamilton SR, Allegra CJ, et al. Molecular biomarkers for the evaluation of colorectal cancer: guideline summary from the American Society for Clinical Pathology, College of American Pathologists, Association for Molecular Pathology, and American Society of Clinical Oncology. J Oncol Pract. 2017;13(5):333–337.

3. Bellizzi AM, Frankel WL. Colorectal cancer due to deficiency in DNA mismatch repair function: a review. *Adv Anat Pathol*. 2009;16(6):405–417.

4. Geiersbach KB, Samowitz WS. Microsatellite instability and colorectal cancer. *Arch Pathol Lab Med.* 2011;135(10):1269–1277.

5. Popat S, Hubner R, Houlston RS. Systematic review of microsatellite instability and colorectal cancer prognosis. *J Clin Oncol*. 2005;23(3):609–618.

6. Kawakami H, Zaanan A, Sinicrope FA. Microsatellite instability testing and its role in the management of colorectal cancer. *Curr Treat Options Oncol.* 2015;16(7):30.

7. Le DT, Uram JN, Wang H, et al. PD-1 blockade in tumors with mismatch-repair deficiency. *N Engl J Med.* 2015;372(26):2509–2520.

8. Provenzale D, Gupta S, Ahnen DJ, et al. NCCN Clinical Practice Guidelines in Oncology: Genetic/Familial High-Risk Assessment: Colorectal. Version 1.2018. https://www.nccn. org/professionals/physician_gls/pdf/genetics_colon.pdf. Accessed Nov. 25, 2018.

9. Shia J. Immunohistochemistry versus microsatellite instability testing for screening colorectal cancer patients at risk for hereditary nonpolyposis colorectal cancer syndrome. Part I. The utility of immunohistochemistry. *J Mol Diagn.* 2008;10(4):293–300.

10. Zhang L. Immunohistochemistry versus microsatellite instability testing for screening colorectal cancer patients at risk for hereditary nonpolyposis colorectal cancer syndrome. Part II. The utility of microsatellite instability testing. *J Mol Diagn.* 2008:10(4):301–307.

11. Bartley AN, Luthra R, Saraiya DS, Urbauer DL, Broaddus RR. Identification of cancer patients with Lynch syndrome: clinically significant discordances and problems in tissue-based mismatch repair testing. *Cancer Prev Res (Phila)*. 2012;5(2):320–327.

12. Stadler ZK, Battaglin F, Middha S, et al. Reliable detection of mismatch repair deficiency in colorectal cancers using mutational load in next-generation sequencing panels. *J Clin Oncol.* 2016;34(18):2141–2147.

4 I CAP TODAY

13. Nowak JA, Yurgelun MB, Bruce JL, et al. Detection of mismatch repair deficiency and microsatellite instability in colorectal adenocarcinoma by targeted next-generation sequencing. *J Mol Diagn.* 2017;19(1):84–91.

14. Gao Z. *Pathology Review & Practice Guide,* 2nd ed. Edmonton, Canada: Brush Education; 2017:744.

Dr. McCracken is a resident physician and Dr. Neff is an assistant professor in the Department of Pathology, Duke University Medical Center, Durham, NC. The authors thank Steven Conlon and Alexandra Scott for their work with image production and processing.

Test yourself

Here are three questions taken from the case report. Answers are online now at www.amp.org/casereports and will be published next month in CAP TODAY.

1. A recent report by Bartley, et al.,¹¹ estimates the rate of discordance between IHC and PCR-based assays for mismatch repair at approximately:

- a. 0.1 percent
- b. 2 percent
- c. 10 percent
- d. 20 percent
- e. 55 percent

2. Why is it important to test for mismatch repair/microsatellite instability status of

colorectal cancers?

- a. It provides key information about tumor staging.
- b. Patients with intact MMR have a better overall prognosis.
- c. Patients with intact MMR should have routine extra-colonic cancer screenings.
- d. It provides potential risk information for patients' family members.

3. Which of the following is the correct interpretation of a tumor's mismatch repair status with intact MMR protein expression by IHC but MSI-high by PCR?

- a. Intact
- b. Deficient
- c. Indeterminate