



PATHOLOGY + LABORATORY MEDICINE + LABORATORY MANAGEMENT

# Molecular techniques in a case of concurrent BCR-ABL1–positive CML and CMML

CAPTODAY and the Association for Molecular Pathology have teamed up to bring molecular case reports to CAPTODAY readers. Here, this month, is case No. 6. (See the February, August, and September 2013 and the May and June 2014 issues for the first five.) AMP members write the reports using clinical cases from their own practices that show molecular testing's important role in diagnosis, prognosis, treatment, and more. Case report No. 6 comes from UT-MD Anderson Cancer Center in Houston. If you would like to submit a case report, please send email to the AMP at amp@amp.org. For more information about the AMP, visit www.amp.org.

# Shalini Verma, MD; Alessandra Ferrajoli, MD; Sa Wang, MD; Lynne V. Abruzzo, MD, PhD; Rachel L. Sargent, MD

Myeloproliferative neoplasms and myelodysplastic/myeloproliferative neoplasms are clonal hematopoietic

neoplasms that often share morphologic features. We report a rare case of two concurrent myeloid neoplasms: chronic myelogenous leukemia, *BCR-ABL1* positive, chronic phase, and chronic myelomonocytic leukemia. This case illustrates the essential role of advanced molecular testing to achieve an appropriate diagnosis, prognosis, and therapeutic course.

## Introduction

The 2008 World Health Organization classification of myeloid neoplasms includes myeloproliferative neoplasms (MPN); myelodysplastic syndromes (MDS); myelodysplastic/myeloproliferative neoplasms (MDS/ MPN); myeloid and lymphoid neoplasms with eosinophilia and abnormalities of PDGFRA, PDGFRB, or FGFR1; and acute myeloid leukemias. The MPN are characterized by a clonal proliferation of one or more of the myeloid lineages and specifically include chronic myelogenous leukemia, BCR-ABL1 positive (CML); chronic neutrophilic leukemia; polycythemia vera; essential thrombocythemia; primary myelofibrosis; chronic eosinophilic leukemia; mastocytosis; and MPN, unclassifiable. MDS/MPN show myeloproliferative and dysplastic features and specifically include chronic myelomonocytic leukemia (CMML); juvenile myelo-



monocytic leukemia; atypical chronic myeloid leukemia, *BCR-ABL1* negative; and MDS/MPN, unclassifiable. Evaluating the genetic aberrations outlined in the 2008 WHO classification for each of these distinct entities, using both cytogenetic

and molecular techniques, is essential for precise classification, prognosis, treatment, and/or minimal residual disease monitoring.

# Patient case

A 74-year-old woman presented in 2008 with anemia, thrombocytopenia, and leukocytosis with absolute monocytosis. Her medical and surgical history included hysterectomy in 1979; modified radical mastectomy, chemotherapy, radiation therapy, tamoxifen, and letrozole for estrogen and progesterone-positive breast carcinoma diagnosed in 1997; partial colectomy for diverticulitis in 2007; hypertension; hypothyroidism; and hyperlipidemia. A complete blood count and bone marrow examination performed at an outside hospital showed a myeloproliferative/myelodysplastic neoplasm best classified as chronic myelomonocytic leukemia (**Table 1**). The patient received interval observational management only.

In October 2011, the patient developed progressive leukocytosis, anemia, and thrombocytopenia. A CBC and bone marrow examination showed a hypercellular marrow (90 percent) with atypical megakaryocytic hyperplasia and dysgranulopoiesis. Conventional cytogenetic studies showed a complex karyotype including t(9;22). FISH studies showed a *BCR-ABL1* rearrangement. Molecular studies for the *JAK2* V617F mutation were negative (Table 1). The patient was diagnosed with chronic myelogenous leukemia, *BCR-ABL1* positive. She was started on imatinib. Although she showed significant leukoreduction, she did not have a complete hematologic response, and she continued to have persistent anemia, thrombocytopenia, and monocytosis.

In April 2012, the patient was referred to our institution for further evaluation and management. Physical examination showed no lymphadenopathy or hepatosplenomegaly. A CBC and bone marrow examination showed a hypercellular marrow with nine percent blasts, atypical megakaryocytic hyperplasia, mild dyserythropoiesis, monocytosis, and mild to moderate reticulin fibrosis. Conventional cytogenetic studies showed a complex karyotype including t(9;22) (**Fig. A**). FISH studies showed a *BCR-ABL1* rearrangement and extra copies of the *BCR-ABL1* fusion signal (**Fig. B** and Table 1).

Despite the cytogenetic findings, a *BCR-ABL1* fusion transcript was not detected by real-time polymerase chain reaction. Nested PCR studies for the *BCR-ABL1* 

transcript revealed an alternative 166-bp *BCR-ABL1* transcript (**Fig. C**), which Sanger sequencing demonstrated to be a B2A3 *BCR-ABL1* fusion transcript with partial deletion of exon 3 of *ABL1* at the fusion junction. A mutation in codon 12 of *NRAS* (NM\_002524: c.34G>Cp.G12R) was also identified (see **Fig. D**, page 56). Other molecular testing and sequencing results are shown in Table 1.

Given the overall clinicopathologic history, the differential diagnosis using the 2008 WHO classification was: **1**) myeloproliferative/myelodysplastic neoplasm, unclassifiable; **2**) therapy-related myeloproliferative/ myelodysplastic neoplasm with acquisition of the Philadelphia (Ph) chromosome as a clonal evolution event; and **3**) CML and concurrent CMML.

Results of conventional cytogenetic, FISH, and *BCR-ABL1* molecular studies were integral in establishing an unequivocal diagnosis of CML, accelerated phase. Furthermore, this case shows many clinicopathologic features that are unusual for CML but support a diagnosis of CMML, including persistent monocytosis, granulocytic dysplasia, and the presence of an *NRAS* mutation. Hence, the patient was considered to have

Year and diagnosis	Peripheral blood analysis	Bone marrow analysis	Cytogenetic analysis	FISH	DNA sequencing
<b>2008</b> CMML	Hgb 7.8 g/dL, Hct 22.9%, MCV 90.8 FL, WBC 22.3 K/µL (neutrophils 88%, lymphocytes 3%, monocytes 8%), PLT 72 K/µL	Hypercellular (90%) with myeloid hyperplasia and dysplasia and dyserythropoiesis	46,XX[20]	Not performed	Not performed
Oct. 2011 CML, <i>BCR-ABL1</i> positive	Hgb 13.3 g/dL, Hct 42.1%, MCV 97.1 FL, WBC 30.9 K/µL (neutrophils 82%, lymphocytes 15%, monocytes 3%), PLT 15 K/µL	Hypercellular (90%) with atypical megakaryocytic hyperplasia and dysgranulopoiesis	47,XX,der(9)t(9;22) (q34;q11.2), ider(22)(q10) t(9;22)(q34;q11.2) [18]/46,XX[2]	<i>BCR-ABL1</i> fusion in 85.7% of nuclei examined	Negative for a <i>JAK2</i> V617F mutation
April 2012 CML, accelerated phase, and CMML	Hgb 11.2 g/dL, Hct 35.4%, MCV 99 FL, WBC 16 K/ μL (promyelocytes 1%, metamyelocytes 3%, neutrophils 56%, lymphocytes 12%, monocytes 27%), PLT 31 K/μL	Hypercellular (90%) with 9% blasts, atypical megakaryocytic hyperplasia, mild dyserythropoiesis, monocytosis, and mild to moderate reticulin fibrosis	47,XX,der(9) t(9;22)(q34;q11.2), ider(22)(q10) t(9;22), +ider(22)(q10) t(9;22)[3]/46, XX[17]	<i>BCR-ABL1</i> fusion in 11.5% of nuclei examined and extra copies of the <i>BCR-ABL1</i> fusion signal	<ol> <li>Alternative 166-bp B2A3 <i>BCR-ABL1</i> fusion transcript</li> <li>Mutation in codon 12 of <i>NRAS</i></li> <li>No mutations in <i>NRAS</i> (codons 13 and 61), <i>KRAS</i> (codons 12, 13, 61), <i>JAK2</i> (codon 617), or <i>ABL1</i> kinase domain of the <i>BCR-ABL1</i> fusion transcript (codons 221–421)</li> </ol>
Feb. 2013 CML and CMML	Pancytopenia	Hypercellular (90%) with atypical megakaryocytic hyperplasia, monocytosis, mild myeloid predominance, and orderly erythropoiesis	47,XX,der(9) t(9;22)(q34;q11.2), ider(22)(q10) t(9;22)[1]/46, XX[19]	Not performed	<ol> <li>B2A3 <i>BCR-ABL1</i> fusion transcript</li> <li>No mutations in <i>NRAS</i> or <i>KRAS</i></li> </ol>

*Table 1. Summary of hematologic, cytogenetic, and molecular findings* 

Abbreviations: fluorescence in situ hybridization, FISH; hemoglobin, Hgb; hematocrit, Hct; mean corpuscular volume, MCV; white blood cell count, WBC; platelets, PLT.

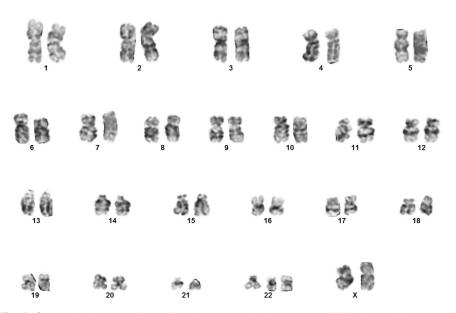

**Fig. A.** Conventional cytogenetic studies show a complex karyotype: 47,XX,der(9)t(9;22)(q34;q11.2), ider(22)(q10)t(9;22),+ider(22)(q10)t(9;22)[3]/46,XX[17].

two separate diseases, CML and CMML, and was started on nilotinib and decitabine. After five months, nilotinib was discontinued owing to pancytopenia. Follow-up peripheral blood, bone marrow, cytogenetic, and molecular findings from February 2013 are shown in Table 1. To date, the patient has been receiving maintenance therapy with decitabine and is being monitored for persistent anemia and thrombocytopenia.

#### **Discussion**

Myeloproliferative neoplasms are characterized by the clonal proliferation of one or more of the myeloid lineages and typically occur in patients in the fifth to seventh decades of life. MDS/MPN include clonal myeloid neoplasms that pre-sent with morphologic findings consistent with MPN as well as dysplastic features that support a diagnosis of MDS. There is frequent morphologic overlap between these distinct neoplasms. Thus, a comprehensive clinical, morphologic, and molecular genetic evaluation should always be performed to facilitate accurate classification, appropriate treatment, and subsequent monitoring of minimal residual disease.

CMML is a clonal hematopoietic neoplasm with both myeloproliferative and myelodysplastic features. It is characterized by **1**) persistent monocytosis (> $1x10^{9}/L$ ) in the peripheral blood; 2) absence of a Ph chromosome and BCR-ABL1 fusion gene; 3) no rearrangement of PDG-FRA or PDGFRB; 4) fewer than 20 percent blasts in the peripheral blood and bone marrow; and 5) dysplasia involving one or more myeloid lineages. CMML can be diagnosed in the absence of convincing myelodysplasia if all other requirements are met and an acquired, clonal cytogenetic, or molecular genetic abnormality is present. A CMML diagnosis can also be made if monocytosis persists for at least three months and all other causes of monocytosis have been excluded. Although clonal cytogenetic abnormalities are found in 20 percent to 40 percent of patients with CMML, none are specific or diagnos-

tic. Up to 40 percent of cases exhibit *RAS* point mutations at diagnosis or during the disease course. Thus, molecular testing for *ABL1*, *PDGFRA*, *PDGFRB*, and *RAS* mutations is important.

CML is a myeloproliferative neoplasm that is associated with the *BCR-ABL1* fusion gene in an abnormal myeloid bone marrow stem cell. Approximately 95 percent of CML cases at diagnosis have the characteristic t(9;22)(q34;q11.2) that results in the Ph chromosome. This translocation juxtaposes *BCR* on chromo-

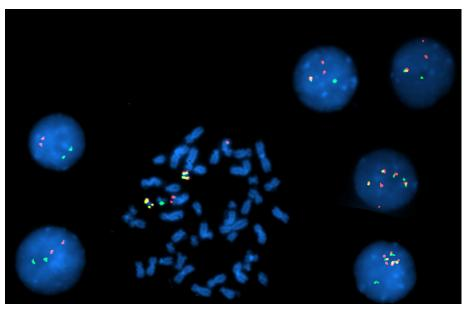

**Fig. B.** Interphase and metaphase FISH studies showed: A nuclear fusion signal with an extra red signal in 1.5 percent of the interphases indicating Ph+ cells; two nuclear fusion signals in two percent of interphases indicating Ph+ cells with an extra copy of the *BCR-ABL1* gene fusion; four nuclear fusion signals in eight percent of interphases indicating Ph+ cells with three extra copies of the *BCR-ABL1* gene fusion; 88.5 percent of the cells were Ph negative.

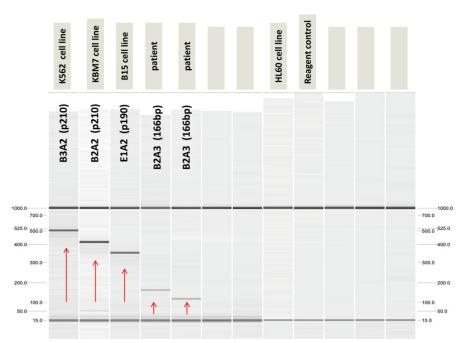

Fig. C. Nested PCR studies for the BCR-ABL1 transcript showed an alternative 166-bp BCR-ABL1 transcript.

some 22 with regions of *ABL1* on chromosome 9. The remaining five percent of CML cases show either variant translocations involving chromosomes 9 and 22 with other additional chromosomes or cryptic translocation of 9q34 and 22q11.2. In all cases, the translocation results in the *BCR-ABL1* fusion transcript. The transcript has enhanced tyrosine kinase activity and is responsible for constitutive activation of several signal transduction pathways and the leukemic phenotype of CML cells. Elucidation of abnormal signaling in CML cells led to the design and synthesis of small molecule therapies, such as imatinib, that target the abnormal tyrosine kinase activity of the *BCR-ABL1* transcript.

Cytogenetic and molecular testing in CML is integral to diagnosis and minimal residual disease (MRD) monitoring. Conventional chromosome analysis is essential for diagnosis and treatment since it establishes the presence of the Ph chromosome in greater than 95 percent of cases. It is also necessary for evaluation of disease progression, as it is the only method that can identify the presence of clonal evolution, which is one of the WHO criteria for CML, accelerated phase. Additional FISH and/or RT-PCR techniques are necessary to identify variant chromosomal abnormalities and establish a baseline *BCR-ABL1* fusion transcript level for future MRD monitoring.

MRD assessment is critical in treatment stratification and prognostication in CML patients. Unlike normal hematopoietic cells, all CML cells harbor the Ph chromosome. Thus, the Ph chromosome is a unique genetic fingerprint that, once detected, forms the basis of MRD monitoring in CML. Conventional cytogenetics can detect the Ph chromosome and other chromosomal changes associated with advancedphase disease. However, more sensitive molecular techniques such as FISH are needed for MRD testing. FISH is a more sensitive method to detect the BCR-ABL1 fusion and has the advantage of routinely interrogating 50 to 200 metaphase or interphase cells. The most sensitive MRD assay is RT-PCR for the chimeric BCR-ABL1 mRNA. This assay can detect one CML cell in approximately 100,000 to 1 million cells and is the backbone for MRD assessment and clinical management.

Despite the well-documented success of imatinib in chronic-phase CML, imatinib resistance inevitably occurs. This resistance typically results from point mutations in *ABL1*,

which blunt imatinib's ability to inhibit the aberrant *BCR-ABL1* kinase activity. Thus, CML patients receiving imatinib who show either loss of response or disease progression are assessed for *ABL1* tyrosine kinase domain mutations via DNA sequencing techniques. If a mutation is present, imatinib is usually replaced with a second- or third-generation tyrosine kinase inhibitor.

# **Conclusion**

Given the frequent morphologic overlap between distinct myeloid neoplasms, a comprehensive clinicopathologic evaluation is essential for precise classification, diagnosis, and treatment. This case emphasizes the significance and utility of multimodal molecular genetic testing to achieve an appropriate diagnosis, prognosis, and therapeutic course in a patient with CML and CMML.

- Borowitz MJ, Bene MC, Harris NL, Porwit A, Matutes E. Chronic myelogenous leukaemia, BCR-ABL1 positive. In: Swerdlow SH, Campo E, Harris NL, et al., eds. WHO Classification of Tumours of Haematopoietic and Lymphoid Tissues. 4th ed. Lyon, France: International Agency for Research on Cancer; 2008:32–37.
- Borowitz MJ, Bene MC, Harris NL, Porwit A, Matutes E. Chronic myelomonocytic leukaemia. In: Swerdlow SH, Campo E, Harris NL, et al., eds. WHO Classification of Tumours of Haematopoietic and Lymphoid Tissues. 4th ed. Lyon, France: International Agency for Research on Cancer; 2008:76–79.
- Muramatsu H, Makishima H, Maciejewski JP. Chronic myelomonocytic leukemia and atypical chronic myeloid leukemia: novel pathogenetic lesions. *Semin Oncol.* 2012;39(1):67–73.

### 5 / CAP TODAY

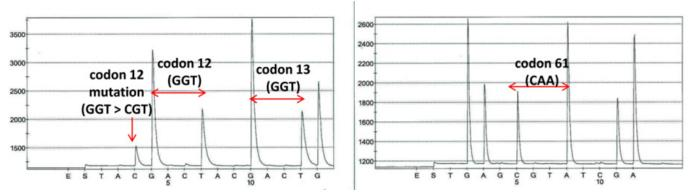

Fig. D. Pyrosequencing analysis of codons 12, 13, and 61 of NRAS. A mutation detected in codon 12 of NRAS (NM\_002524: c.34G>Cp.G12R). No mutations detected in codons 13 or 61.

- 4. Bacher U, Haferlach T, Schnittger S, Kreipe H, Kröger N. Recent advances in diagnosis, molecular pathology and therapy of chronic myelomonocytic leukaemia. Br J Haematol. 2011;153(2):149–167.
- 5. Baccarani M, Saglio G, Goldman J, et al. Evolving concepts in the management of chronic myeloid leukemia: recommendations from an expert panel on behalf of the European LeukemiaNet. Blood. 2006;108(6):1809-1820.
- 6. O'Brien S, Berman E, Bhalla K, et al. Chronic myelogenous leukemia. J Natl Compr Canc Netw. 2007;5(5):474-496.
- 7. Kantarjian H, Schiffer C, Jones D, Cortes J. Monitoring the response and course of chronic myeloid leukemia in the modern era of BCR-ABL tyrosine kinase inhibitors: practical advice on the use and interpretation of monitoring methods. Blood. 2008;111(4):1774-1780.
- 8. Khorashad JS, de Lavallade H, Apperley JF, et al. Finding of kinase domain mutations in patients with chronic phase chronic myeloid leukemia responding to imatinib may identify those at high risk of disease progression. J Clin Oncol. 2008;26(29):4806-4813.
- 9. Fava C, Kantarjian H, Cortes J. Molecular resistance: an early indicator for treatment change? Clin Lymphoma Myeloma Leuk. 2012;12(2):79-87.

Dr. Verma was a molecular genetic pathology fellow, Dr. Wang is an associate professor, Dr. Abruzzo was a professor, and Dr. Sargent was an assistant professor—all in the Department of Hematopathology at UT-MD Anderson Cancer Center, Houston, where Dr. Ferrajoli is an associate professor, Department of Leukemia, Division of Cancer Medicine. Dr. Verma is now a molecular genetic pathologist/hematopathologist at Clarient in Aliso Viejo, Calif. Dr. Abruzzo is now a professor in the Department of Pathology and Laboratory Medicine, Ohio State University Wexner Medical Center, Columbus. Dr. Sargent is now an assistant professor in the Department of Pathology and Laboratory Medicine, The Hospital of the University of Pennsylvania, Philadelphia.

# AMP CAP TODAY **Test yourself**

Here are three questions taken from the case report. Answers are online now at www.amp.org/casereviews and will be published next month in CAPTODAY.

**1.** Which of the following molecular techniques is critical for the diagnosis and minimal residual disease monitoring of CML, BCR-ABL1 positive?

- a) Conventional cytogenetics
- b) Real-time PCR c) FISH
- d) PCR-based DNA sequencing

e) All of the above

**2.** Which of the following molecular techniques is most commonly utilized to detect ABL1 tyrosine kinase domain point mutations?

a) Conventional cytogenetics

- b) FISH
- c) Southern blot analysis
- d) PCR-based DNA sequencing
- e) Real-time PCR

**3.** Molecular testing of which of the following genes is integral to establishing the diagnosis of CMML?

- a) PDGFRA
- b) PDGFRB
- c) BCR-ABL1 rearrangement d) RAS
- e) All of the above