## CAP TODAY

PATHOLOGY + LABORATORY MEDICINE + LABORATORY MANAGEMENT

## MYC amplification identified in an EML4-ALK-positive lung adenocarcinoma with primary resistance to targeted therapy

CAP TODAY and the Association for Molecular Pathology have teamed up to bring molecular case reports to CAP TODAY readers. AMP members write the reports using clinical cases from their own practices that show molecular testing's important role in diagnosis, prognosis, and treatment. The following report comes from the University of Minnesota. If you would like to submit a case report, please send an email to the AMP at amp@amp.org. For more information about the AMP and all previously published case reports, visit www.amp.org.

Guang Yang, MD, PhD; Michelle Dolan, MD Haixia Qin, MD, PhD; Manish R. Patel, DO Sophia Yohe, MD; Andrew C. Nelson, MD, PhD

The advent of genomically targeted therapy and immunotherapy has greatly altered the clinical management of advanced non-small cell lung cancer (NSCLC). Molecular testing is recommended for sensitizing EGFR mutations, ALK fusions, ROS1 fusions, BRAF V600E, NTRK fusions, RET fusions, and MET exon 14 skipping alterations.2 Anaplastic lymphoma kinase (ALK) gene rearrangements are identified in about three to seven percent of NSCLC cases, with the echinoderm microtubule-associated protein-like 4 (EML4) gene being the most common fusion partner.<sup>3</sup>

Multiple small molecule inhibitors targeting ALK fusion proteins have been developed, and the use of these new therapies has significantly improved the overall survival of patients with *ALK*-rearranged NSCLC.<sup>4</sup> However, as with many targeted therapies, eventual resistance to ALK inhibitors and disease progression are often observed in NSCLC patients.<sup>5,6</sup> Primary resistance refers to a lack of tumor response from the initiation of the targeted therapy, whereas secondary resistance is defined as disease progression after an initial partial or com-

plete response to treatment.<sup>7</sup> Although most studies focus on various secondary-resistance mechanisms along with therapeutic strategies, the molecular mechanisms of primary resistance to ALK inhibitors in *ALK*-rearranged NSCLC are not well documented.<sup>8</sup>

We report a case with primary

case report

resistance to ALK inhibitors in *EML4-ALK*-positive lung adenocarcinoma with concomitant *MYC* amplification.

We also review the related literature and discuss possible therapeutic strategies to overcome this primary resistance to ALK inhibitors.

Case presentation. A 68-year-old Caucasian female nonsmoker presented with a two-month history of dry cough, shortness of breath, worsening mid-thoracic back pain, and new onset mid-sternal chest pain. Chest computed tomography pulmonary angiogram with contrast showed two 10-12-mm solid pulmonary nodules in the right upper lobe. A positron emission tomography scan of the neck, chest, abdomen, and pelvis demonstrated widespread metastases in bones, liver, adrenal, and retroperitoneal lymph nodes. Magnetic resonance imaging of the brain detected

numerous punctate brain metastases.

Endobronchial ultrasound-guided fine-needle aspiration of station 10L lymph node showed non-small cell carcinoma. Tumor cells demonstrated weak, patchy nuclear positivity for TTF-1 and were negative for p40. Based on these findings, a diagnosis of adenocarcinoma of pulmonary origin was made (**Fig. 1**, next page). PD-L1 immunohistochemistry (Ventana clone SP263) showed low expression (tumor proportion score between one and two percent).

DNA-based nextgeneration sequencing was performed using a custom-designed targeted 61gene hotspot panel,

which covers single nucleotide variants (SNV) and small insertions / deletions (indel). Library preparation was carried out by tagmentation following Nextera protocols (Nextera XT library preparation, Illumina). The enriched libraries were sequenced on an Illumina MiSeq instrument to a target of 1.5 million reads per sample. No actionable SNV or small indel were detected in the genes sequenced (ALK, BRAF, EGFR, ERBB2, IDH1, IDH2, KRAS, MET, NRAS, PIK-3CA, RET, and TP53).

A parallel RNA-based targeted NGS assay was performed for the simultaneous assessment of fusions, exon skipping, and other expression targets frequently observed in NSCLC. Targeted RNA-Seq libraries were pre-

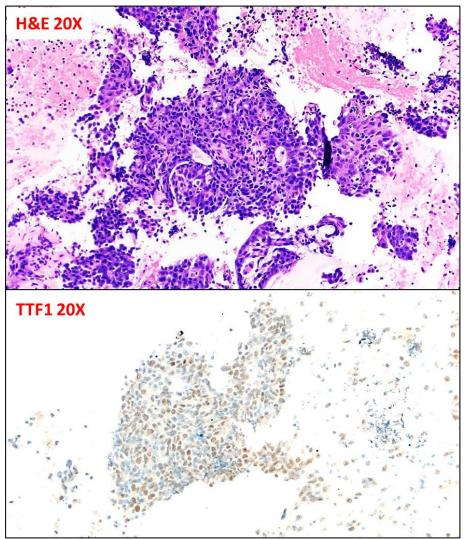

**Fig. 1.** Endobronchial ultrasound-guided fine-needle aspiration of station 10L lymph node. H&E  $20 \times$ : variable-sized fragments of tumor cells (upper image). TTF1  $20 \times$ : tumor cells show weak, patchy nuclear positive for TTF-1 (lower image).

pared using the Quantidex NGS RNA Lung Cancer Kit (Asuragen) according to the manufacturer's instructions. *EML4-ALK* gene rearrangement (*EML4* exon 20 fused to *ALK* exon 20) was detected. Based on this finding, the patient was treated with alectinib, a highly potent second-generation ALK-specific kinase inhibitor, 600 mg twice daily. No conventional chemotherapy was used.

The patient's clinical symptoms were initially stable, but within one month she developed headaches and had evidence of progression by restaging MRI, which showed many new enhancing intracranial lesions. Guardant360 74-gene cell-free DNA (cfDNA) NGS assay (Guardant

Health) with a clinical sensitivity of 85 percent9 was performed on peripheral blood specimen and identified EML4-ALK fusion (11.2 percent cfDNA). This assay also showed the unexpected finding of high-level MYC amplification with an estimated plasma copy number of 33.9 (normal copy number=2).10 No ALK mutations associated with resistance to inhibitors, or bypass mutations in other pathway genes, were identified. Immunohistochemical analysis of c-Myc (clone Y69 from Abcam) performed on the lymph node fine-needle aspiration specimen obtained at diagnosis (i.e. before therapy) demonstrated strong diffuse nuclear MYC positivity in most of the neoplastic

cells (**Fig. 2**, upper image [next page]). Fluorescence in situ hybridization on the same diagnostic material using a breakapart probe to the *MYC* locus (Abbott Laboratories) showed amplification of the 5′ (centromeric) portion of the probe (Fig. 2, lower image).

Because of the symptomatic progression of the patient's multiple brain metastases, the patient was treated with steroids and later with palliative whole brain radiotherapy. Several days later she was admitted with sepsis due to suspected aspiration pneumonitis, postobstructive pneumonia, and right-sided pleural effusion. After admission the patient was started on antibiotics, but her overall condition rapidly deteriorated and she died of acute respiratory failure three months after starting targeted therapy.

**Discussion.** Over half of newly diagnosed patients with lung cancer have metastatic disease at the time of diagnosis, making surgical intervention ineffective. 11 Therapy targeted at the underlying molecular abnormality has significantly improved the clinical outcomes of subgroups of NSCLC patients with actionable mutations in EGFR, ALK, ROS1, RET, BRAF V600E, MET exon 14, and NTRK.12 Multiple ALK tyrosine kinase inhibitors, including crizotinib, ceritinib, alectinib, brigatinib, and lorlatinib, have been approved by the Food and Drug Administration for the treatment of patients with advanced ALK-positive NSCLC.<sup>13</sup>

Among these TKIs, alectinib is currently considered the preferred first-line treatment because of its clinical activity and favorable toxicity profile.<sup>2</sup> According to a recent study, alectinib is more effective than standard chemotherapy in patients with advanced or metastatic *ALK*-positive NSCLC, with a median progression-free survival significantly longer with alectinib than with chemotherapy (9.6 months versus 1.4 months).<sup>14</sup> Studies have also demonstrated that in patients with advanced *ALK*-rear-

ranged NSCLC, alectinib has a higher brain penetration<sup>15</sup> and overall central nervous system response rate<sup>15</sup> than crizotinib (85.7 percent versus 71.4 percent, respectively).

Although the use of ALK TKIs has led to marked improvements in response and survival, patients with ALK-rearranged NSCLC inevitably develop secondary resistance.16 Current research on resistance to ALK inhibitors in NSCLC largely focuses on identifying and characterizing the molecular mechanisms causing secondary resistance, such as mutations or amplification of *ALK* and "bypass track" activation via mutations in EGFR and PIK3CA, amplification of MET and KIT, and IGF1R activation.7 Secondary mutations in the ALK kinase domain were observed in about 50 percent of the ALK-rearranged NSCLC cases with resistance to second-generation ALK TKIs.<sup>17</sup> In a study of 51 ALK-positive NSCLC patients who had progressive disease upon treatment with crizotinib, the most common ALK resistance mutations were L1196M and G1269A, detected in seven percent and four percent of these patients, respectively. Other mutations identified were C1156Y (two percent), G1202R (two percent), I1171T (two percent), S1206Y (two percent), and E1210K (two percent).18 However, mechanisms of primary resistance to ALK inhibitors are less well characterized.

Our patient was treated with a second-generation ALK inhibitor, alectinib, shortly after her diagnosis of metastatic EML4-ALK-positive lung adenocarcinoma. Her tumor showed no objective response to this targeted therapy, with radiologic evidence of progression within one month of therapy initiation. Because the median overall survival for stage III/IV ALK-positive NSCLC patients treated with alectinib is 48.2 months,<sup>19</sup> this patient's rapid deterioration and death after ALK targeted therapy was unexpected. In light of the rapid disease progression while on alectinib,

we hypothesized that this patient's aggressive clinical course was likely due to a primary resistance mechanism not characterized in the guideline-focused genomic assays performed at diagnosis.

The cfDNA assay performed at the time of progression identified high-level *MYC* amplification, which was retrospectively confirmed to be present at diagnosis by IHC and FISH studies performed on pretreatment specimens.

Resistance to ALK inhibitors due to MYC amplification has been reported. Rihawi, et al.,<sup>20</sup> reported the

presence of *ALK* rearrangement together with *MYC* amplification in a patient with stage IV NSCLC who failed to respond to crizotinib and ceritinib and had rapid disease progression. Based on in vitro studies using a human *EML4-ALK*—rearranged NSCLC cell line with *MYC* overexpression, these cells showed reduced sensitivity to crizotinib and alectinib that was reversed by MYC inhibitors and CDK4/6 inhibitors.<sup>20</sup>

Another study by Alidousty, et al.,<sup>21</sup> investigated a possible mechanism for *MYC*-dependent resistance to ALK inhibitors in *TP53*-mutated

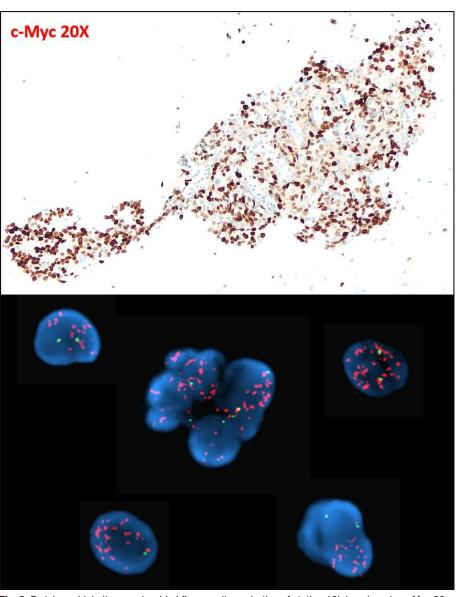

**Fig. 2.** Endobronchial ultrasound-guided fine-needle aspiration of station 10L lymph node. c-Myc 20×: tumor cells show strong nuclear positive for c-Myc (clone Y69 from Abcam) (upper image). FISH using a dual-color breakapart probe to the *MYC* locus (Abbott Laboratories) shows amplification of the 5' (orange, centromeric) portion of the probe; two signals for the green (3' telomeric) probe (lower image).

ALK-positive NSCLC patients. They propose that MYC amplification leads to increased expression of the EML4-ALK fusion gene by binding its promoter, causing resistance to ALK inhibitors.

Our case further supports the notion that *MYC* amplification may be pathogenetically linked to primary resistance in *ALK*-rearranged NSCLC and is associated with a poorer outcome. MYC inhibition (either directly or through CDK4/6 inhibitors) may overcome this resistance mechanism.<sup>12</sup>

However, it is worth mentioning that *MYC* amplification-related potential primary resistance to EGFR TKIs was also reported in lung adenocarcinoma patients with EGFR-activating mutations.<sup>22</sup>

Conclusion. We report a case of primary resistance to ALK inhibitors in EML4-ALK-positive lung adenocarcinoma with concomitant MYC amplification. The few similar cases reported in the literature have had a more aggressive clinical course compared with other ALK-rearranged NSCLC cases. We highlight this case because it demonstrates the important role of MYC amplification in the molecular mechanism of primary resistance to ALK inhibitors; assessment of MYC amplification for such patients may help guide prognostication and therapy. Patients with ALKrearranged NSCLC and MYC amplification may need other agents against downstream targets, such as CDK4/6 inhibitors, to overcome MYC amplification-associated primary resistance to ALK inhibitors. However, given the limited number of cases reported, further study is needed to make definitive conclusions regarding precision therapy in this clinical setting.

- 1. Rajurkar S, Mambetsariev I, Pharaon R, et al. Nonsmall cell lung cancer from genomics to therapeutics: a framework for community practice integration to arrive at personalized therapy strategies. *J Clin Med.* 2020;9(6):1870.
- Yang SR, Schultheis AM, Yu H, Mandelker D, Ladanyi M, Büttner R. Precision medicine in nonsmall cell lung cancer: current applications and fu-

- ture directions. Semin Cancer Biol. Published online July 27, 2020. doi: 10.1016/j.semcancer.2020.07.009.
- 3. Sharma GG, Mota I, Mologni L, Patrucco E, Gambacorti-Passerini C, Chiarle R. Tumor resistance against ALK targeted therapy—where it comes from and where it goes. *Cancers* (Basel). 2018;10(3):62.
- 4. Pacheco JM, Gao D, Smith D, et al. Natural history and factors associated with overall survival in stage IV ALK-rearranged non-small cell lung cancer. *J Thorac Oncol.* 2019;14(4):691–700.
- 5. Shaw AT, Engelman JA. ALK in lung cancer: past, present, and future. *J Clin Oncol*. 2013;31(8):1105–1111.
- Rothenstein JM, Chooback N. ALK inhibitors, resistance development, clinical trials. *Curr Oncol*. 2018;25(suppl 1):559–567.
- 7. Lin JJ, Riely GJ, Shaw AT. Targeting ALK: precision medicine takes on drug resistance. *Cancer Discov*. 2017;7(2):137–155.
- 8. Duchemann B, Friboulet L, Besse B. Therapeutic management of ALK+ nonsmall cell lung cancer patients. *Eur Respir J.* 2015;46(1):230–242.
- 9. Lanman RB, Mortimer SA, Zill OA, et al. Analytical and clinical validation of a digital sequencing panel for quantitative, highly accurate evaluation of cell-free circulating tumor DNA. *PLoS One*. 2015;10(10):e0140712.
- 10. Odegaard JI, Vincent JJ, Mortimer S, et al. Validation of a plasma-based comprehensive cancer genotyping assay utilizing orthogonal tissue- and plasma-based methodologies. *Clin Cancer Res.* 2018;24(15):3539–3549.
- 11. Siegel RL, Miller KD, Jemal A. Cancer statistics, 2020. *CA Cancer J Clin*. 2020;70(1):7–30.
- 12. Alexander M, Kim SY, Cheng H. Update 2020: management of non-small cell lung cancer. *Lung*. 2020;198(6):897–907.
- 13. Chen R, Manochakian R, James L, et al. Emerging therapeutic agents for advanced non-small cell lung cancer. *J Hematol Oncol*. 2020;13(1):58.
- 14. Gourd E. Alectinib superior to chemotherapy in advanced ALK + NSCLC. *Lancet Oncol*. 2018;19(6):e285.
- 15. Lockney NA, Wu AJ. Alectinib for the management of ALK-positive non-small cell lung cancer brain metastases. *J Thorac Dis.* 2017;9(2):E152–E154.
- 16. Pailler E, Faugeroux V, Oulhen M, et al. Acquired resistance mutations to ALK inhibitors identified by single circulating tumor cell sequencing in ALK-rearranged non-small-cell lung cancer. *Clin Cancer Res.* 2019;25(22):6671–6682.
- 17. Mizuta H, Okada K, Araki M, et al. Gilteritinib overcomes lorlatinib resistance in ALK-rearranged cancer. *Nat Commun*. 2021;12(1):1261.
- 18. Gainor JF, Dardaei L, Yoda S, et al. Molecular mechanisms of resistance to first- and second-generation ALK inhibitors in ALK-rearranged lung cancer. *Cancer Discov.* 2016;6(10):1118–1133.
- 19. Mok T, Camidge DR, Gadgeel SM, et al. Updated overall survival and final progression-free survival data for patients with treatment-naive advanced ALK-positive non-small-cell lung cancer in the ALEX study. *Ann Oncol.* 2020;31(8):1056–1064.
- 20. Rihawi K, Alfieri R, Fiorentino M, et al. MYC

- amplification as a potential mechanism of primary resistance to crizotinib in ALK-rearranged non-small cell lung cancer: a brief report. *Transl Oncol.* 2019;12(1):116–121.
- 21. Alidousty C, Baar T, Martelotto LG, et al. Genetic instability and recurrent MYC amplification in ALK-translocated NSCLC: a central role of TP53 mutations. *J Pathol.* 2018;246(1):67–76.
- 22. Zhong J, Li L, Wang Z, et al. Potential resistance mechanisms revealed by targeted sequencing from lung adenocarcinoma patients with primary resistance to epidermal growth factor receptor (EGFR) tyrosine kinase inhibitors (TKIs). *J Thorac Oncol.* 2017;12(12):1766–1778.

Dr. Yang was instructor (at the time the case report was written), Department of Laboratory Medicine and Pathology; Dr. Dolan is associate professor, Department of Laboratory Medicine and Pathology; Dr. Qin is a fellow, Division of Hematology, Oncology and Transplantation; Dr. Patel is associate professor of medicine, Division of Hematology, Oncology and Transplantation; Dr. Yohe is associate professor, Department of Laboratory Medicine and Pathology; and Dr. Nelson is associate professor, Department of Laboratory Medicine and Pathology—all at the University of Minnesota Medical School, Minneapolis. Dr. Yang is now assistant professor of clinical pathology and laboratory medicine, University of Pennsylvania Perelman School of Medicine.

## Test yourself

Here are three questions taken from the case report. Answers are online now at www.amp. org/casereports and will be published next month in CAP TODAY.

- **1.** Which statement is true about *ALK* gene rearrangements in NSCLC?
- a. *EML4* gene is the most common fusion partner.
- b. It is usually associated with poor prognosis.
- c. It is the most common molecular aberration in NSCLC.
- d. No FDA-approved targeted therapy is available.
- **2.** Which of the following is (are) considered as possible mechanism(s) for therapeutic resistance to ALK inhibitors?
- a. ALK gene amplification.
- b. MYC amplification.
- c. MET amplification.
- d. All of the above.
- **3.** Which of the following has (have) been approved by the FDA for the treatment of advanced *ALK*-positive NSCLC?
- a. Crizotinib.
- b. Alectinib.
- c. Brigatinib.
- d. All of the above.